25 year old Female, hemoperitoneum

Dr. Muhammad Asad

Low Magnification

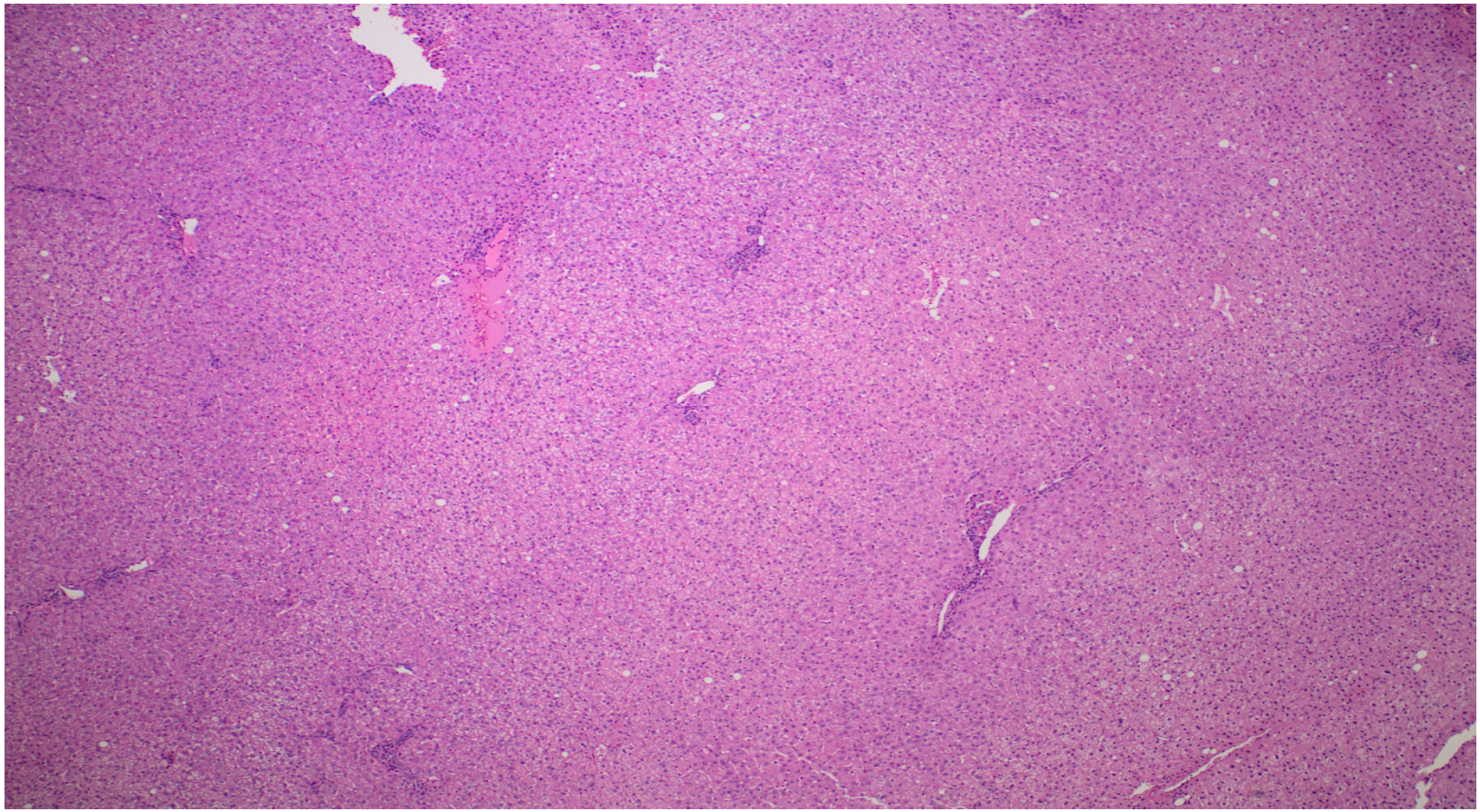

High Magnification

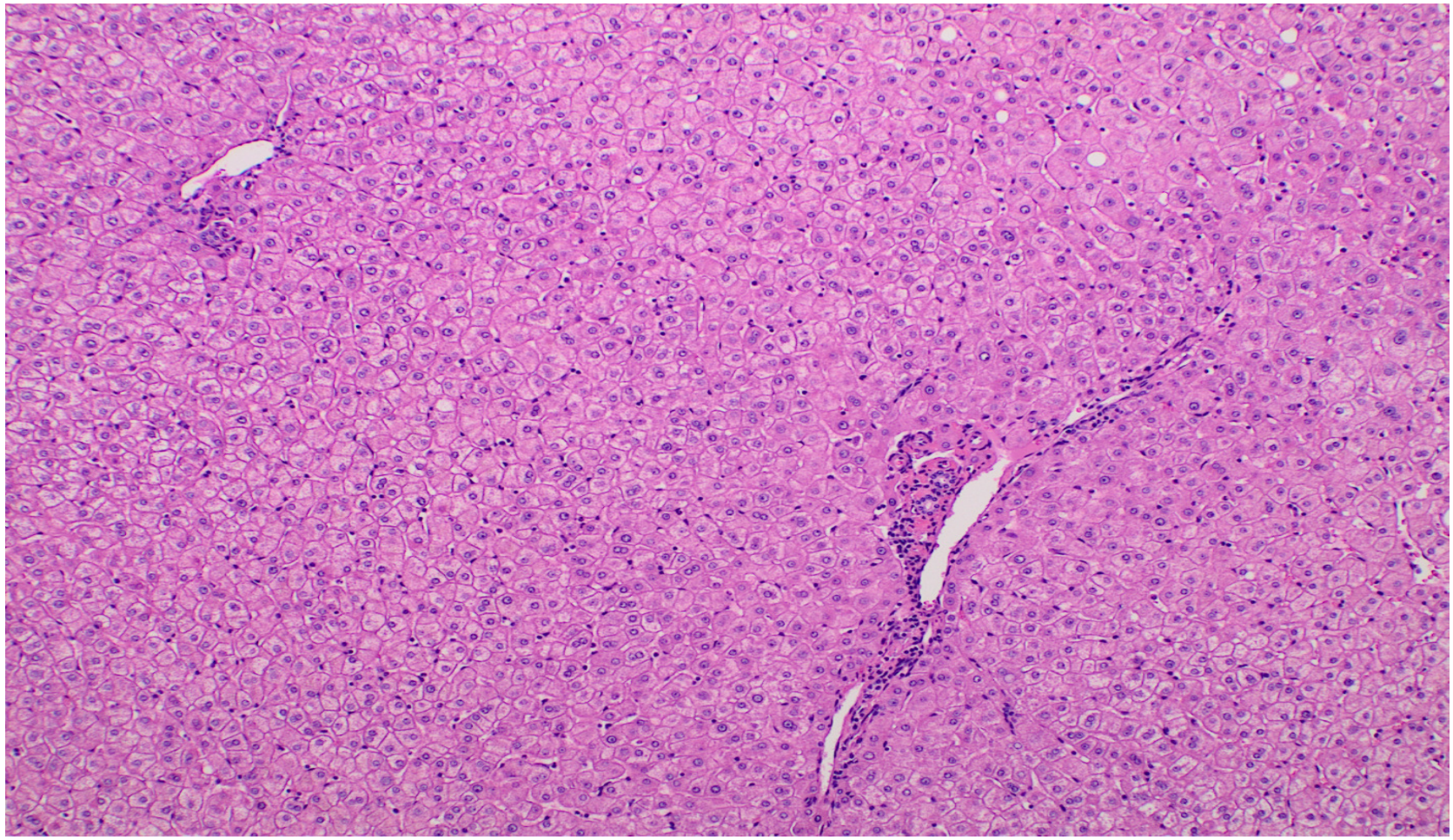

Low Magnification

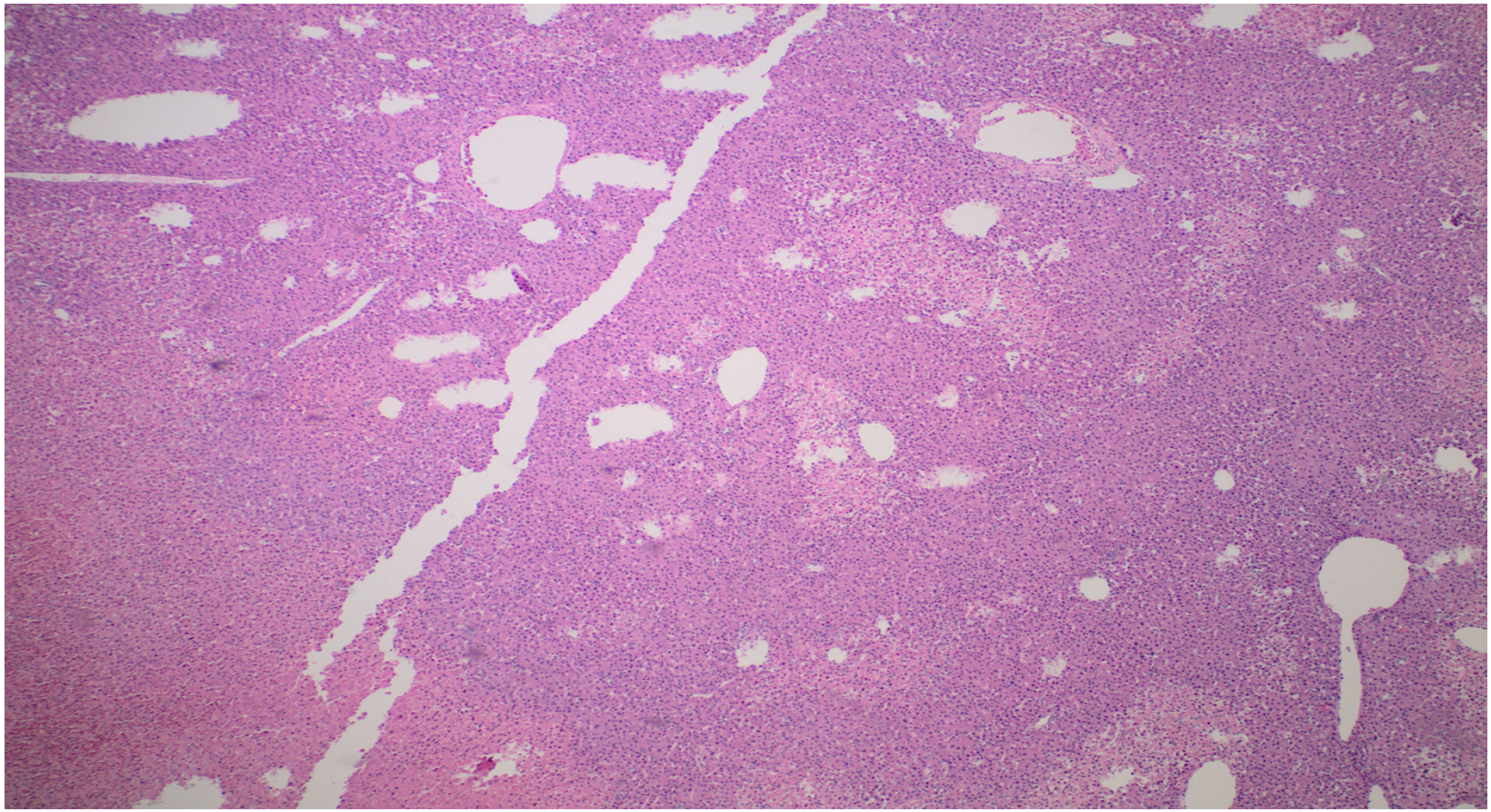
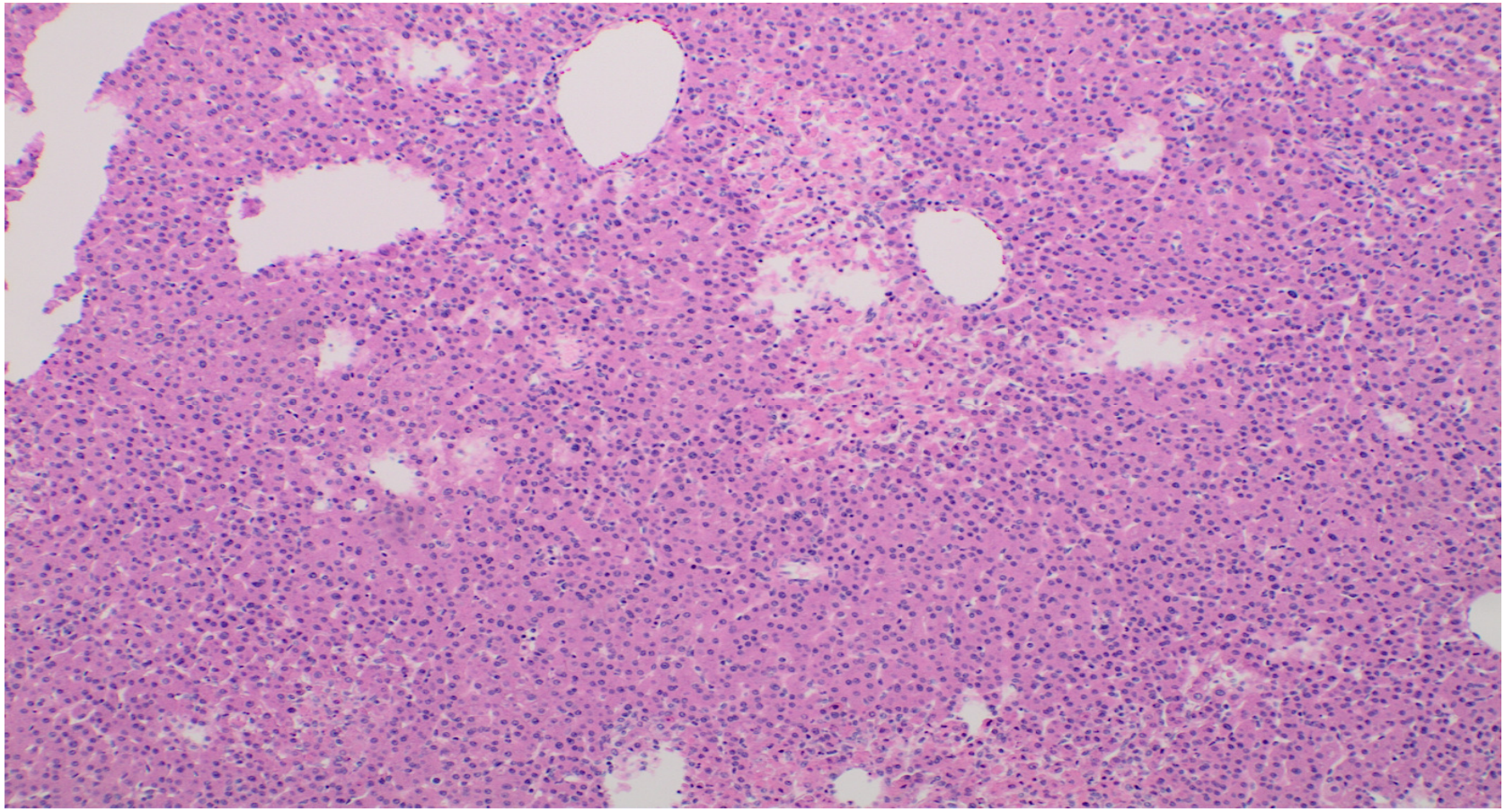
High Magnification