GUT-C Case Presentation

Elise Gelwan

The Hospital of Central Connecticut

June 9, 2022

Clinical History
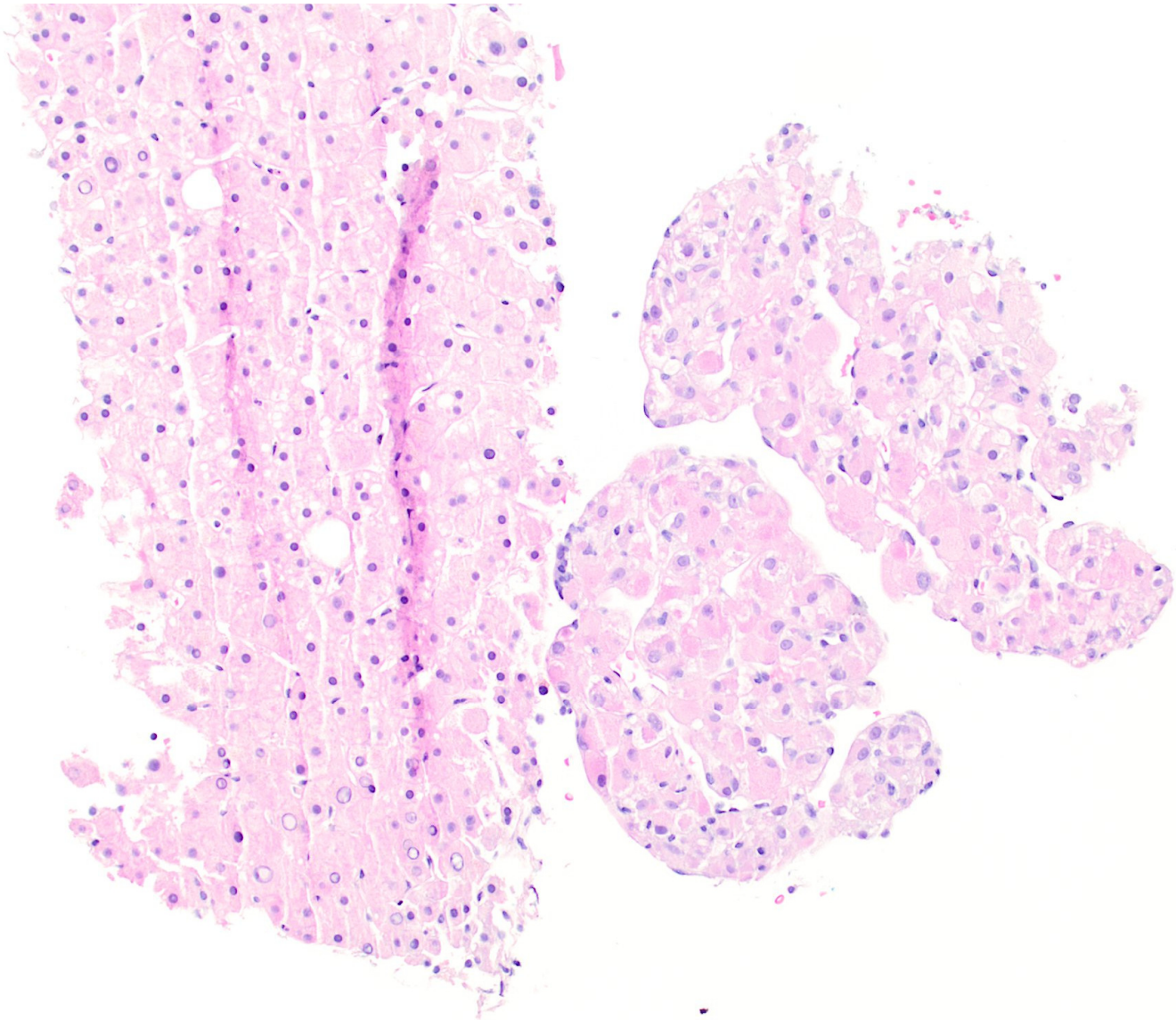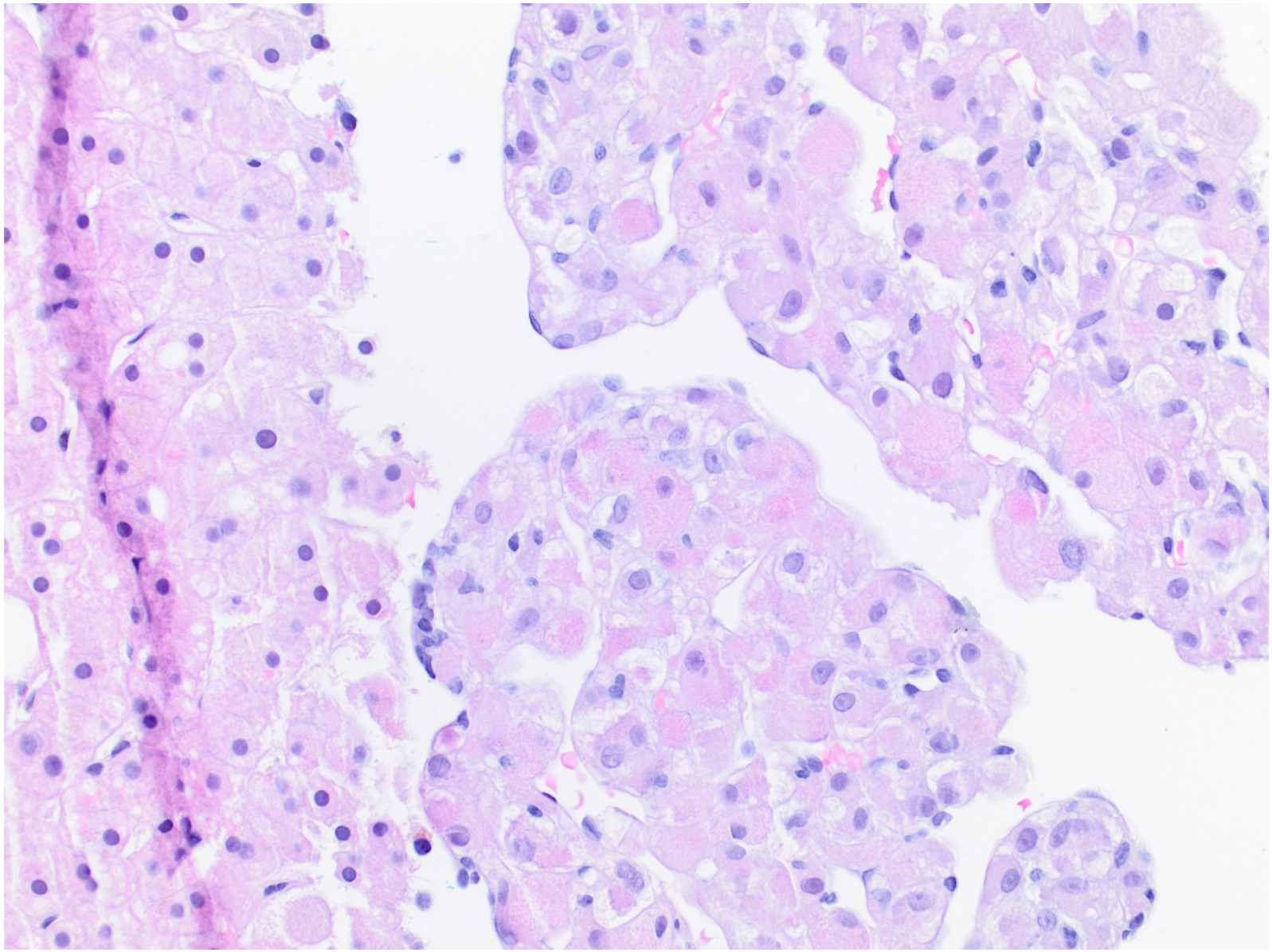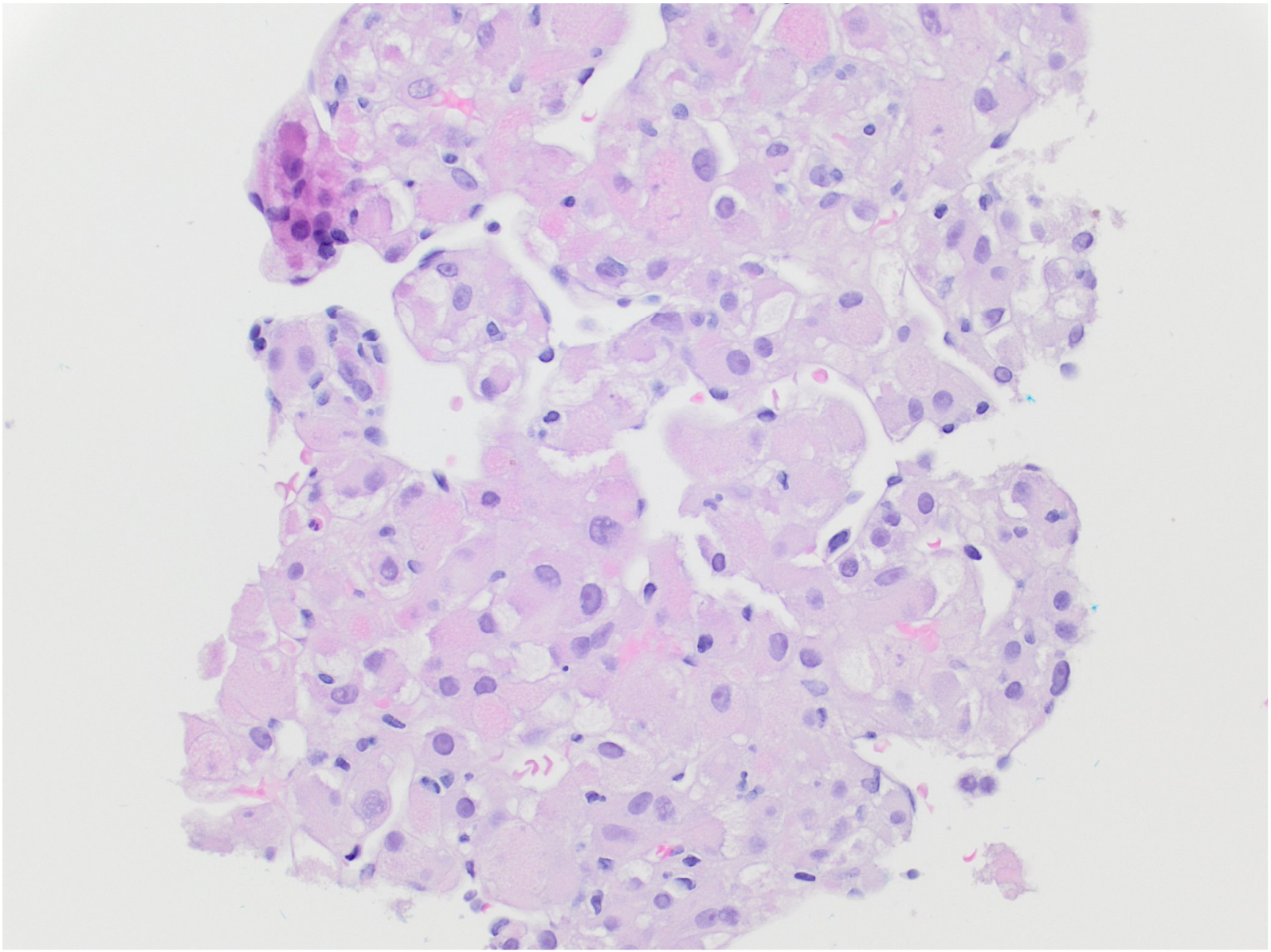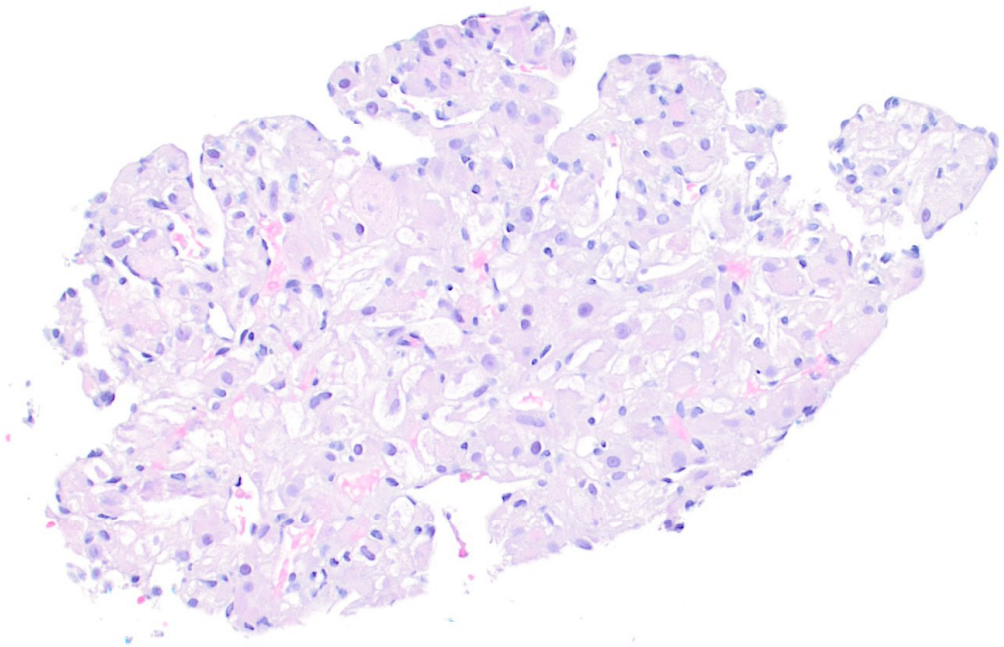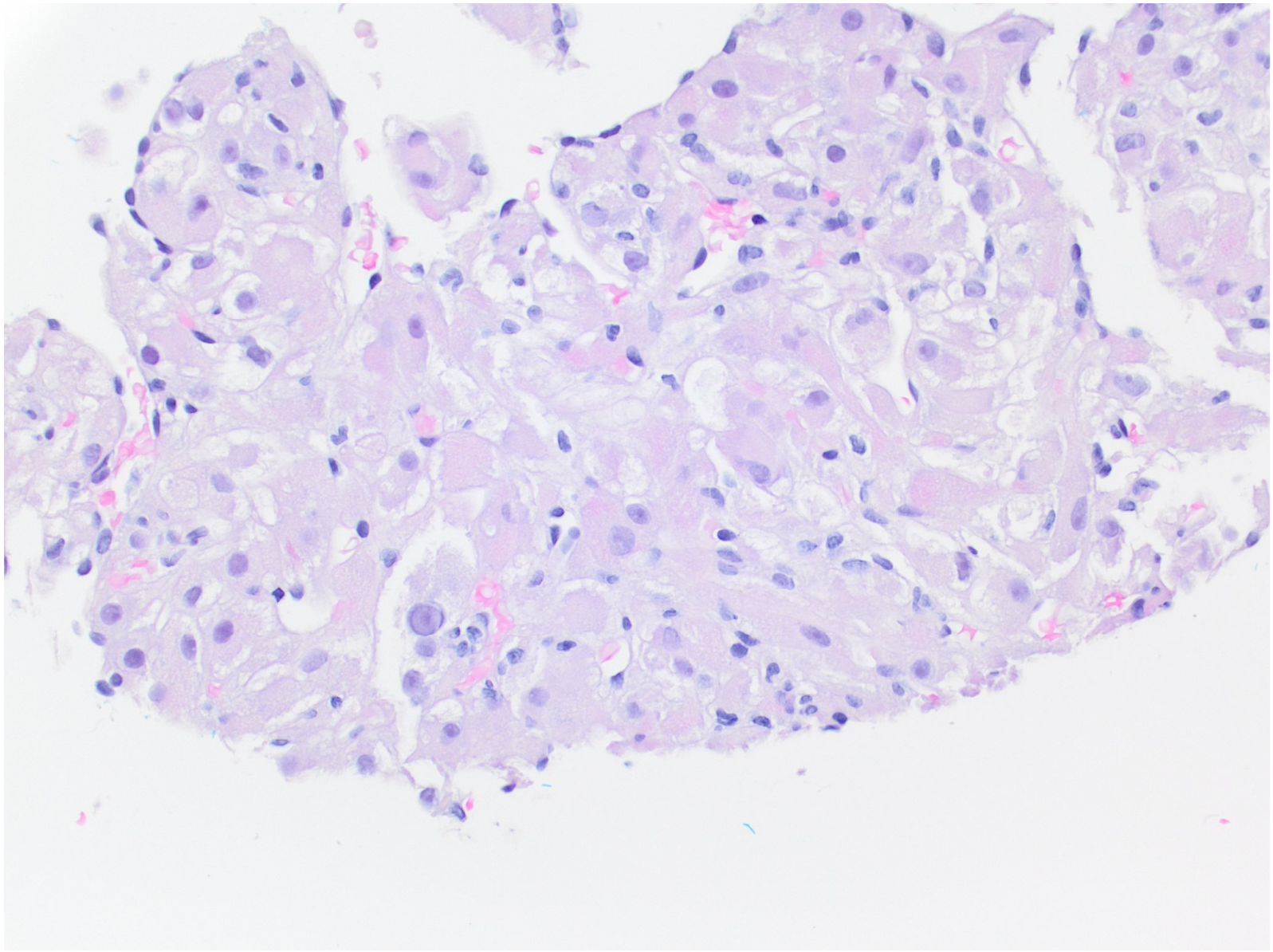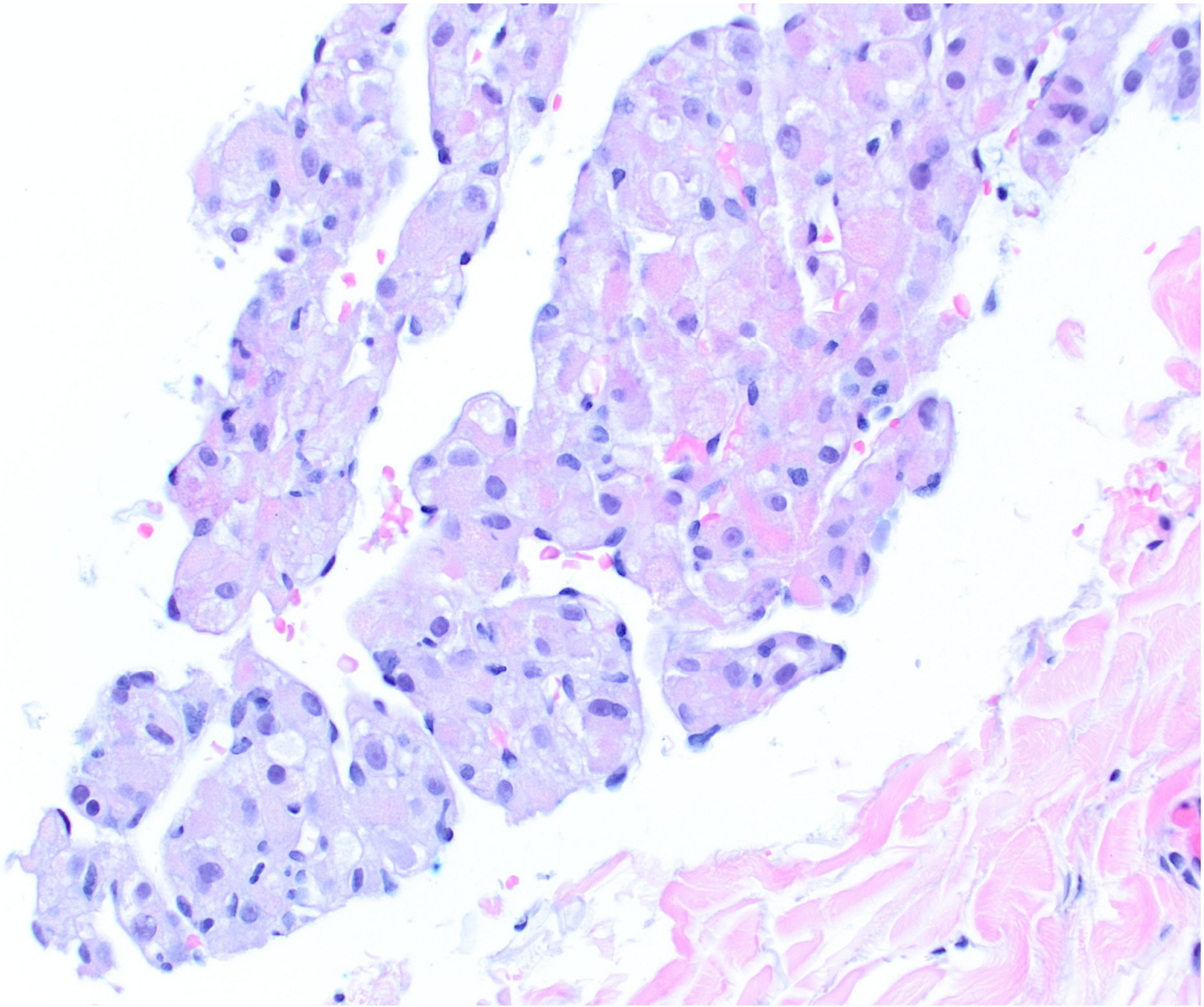
- 78 year-old woman with a 1 cm subcapsular liver mass
- Ultrasound-guided biopsy performed