Gut-C Case Presentation

Binny Khandakar, MBBS, MD
GI-Liver Pathology Fellow
Yale New Haven Hospital

1/26/2023

Yale SCHOOL OF MEDICINE

Clinical history

- 52/F with cecal mass
- Right hemicolectomy

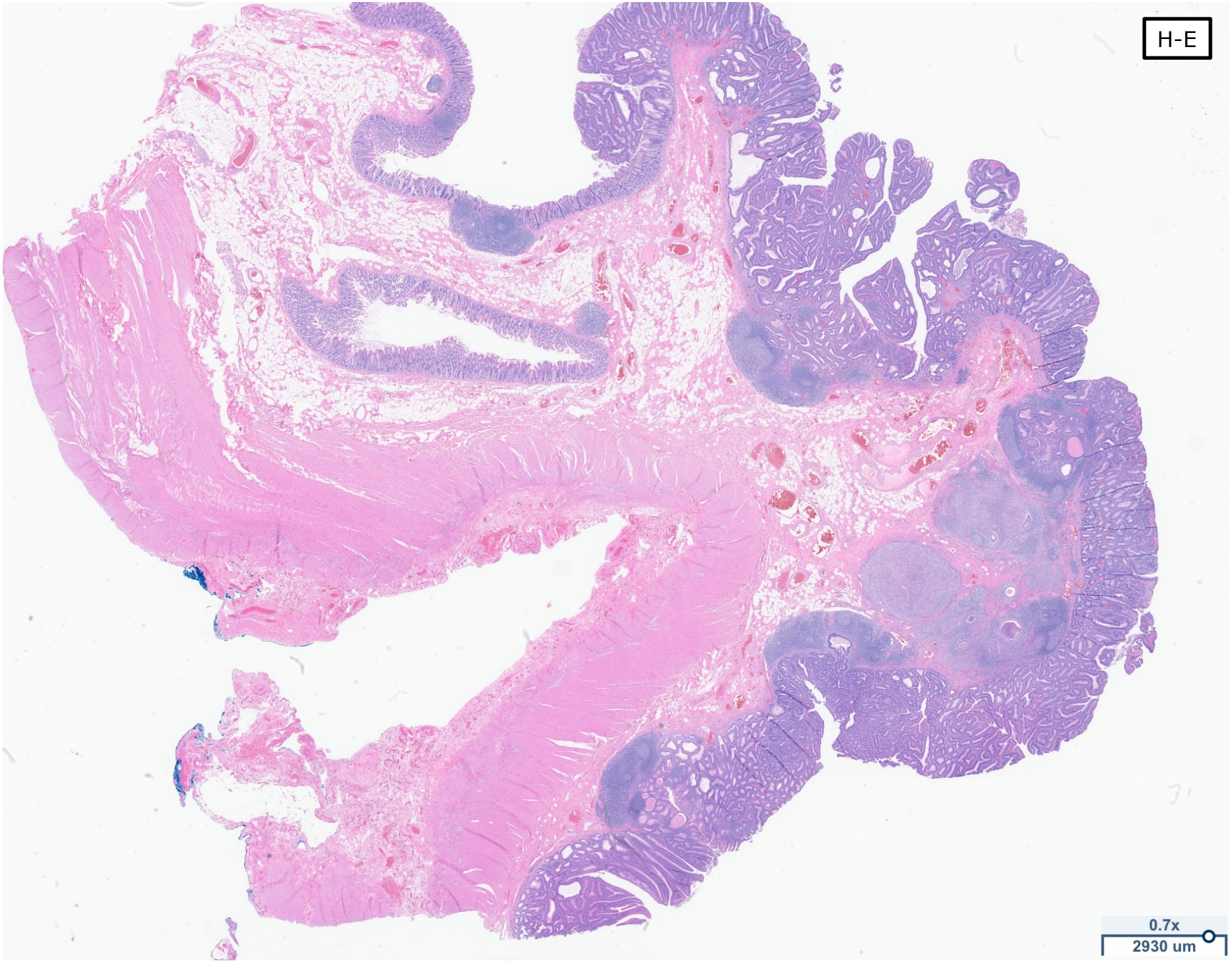
H-E
0.7x
2930 um

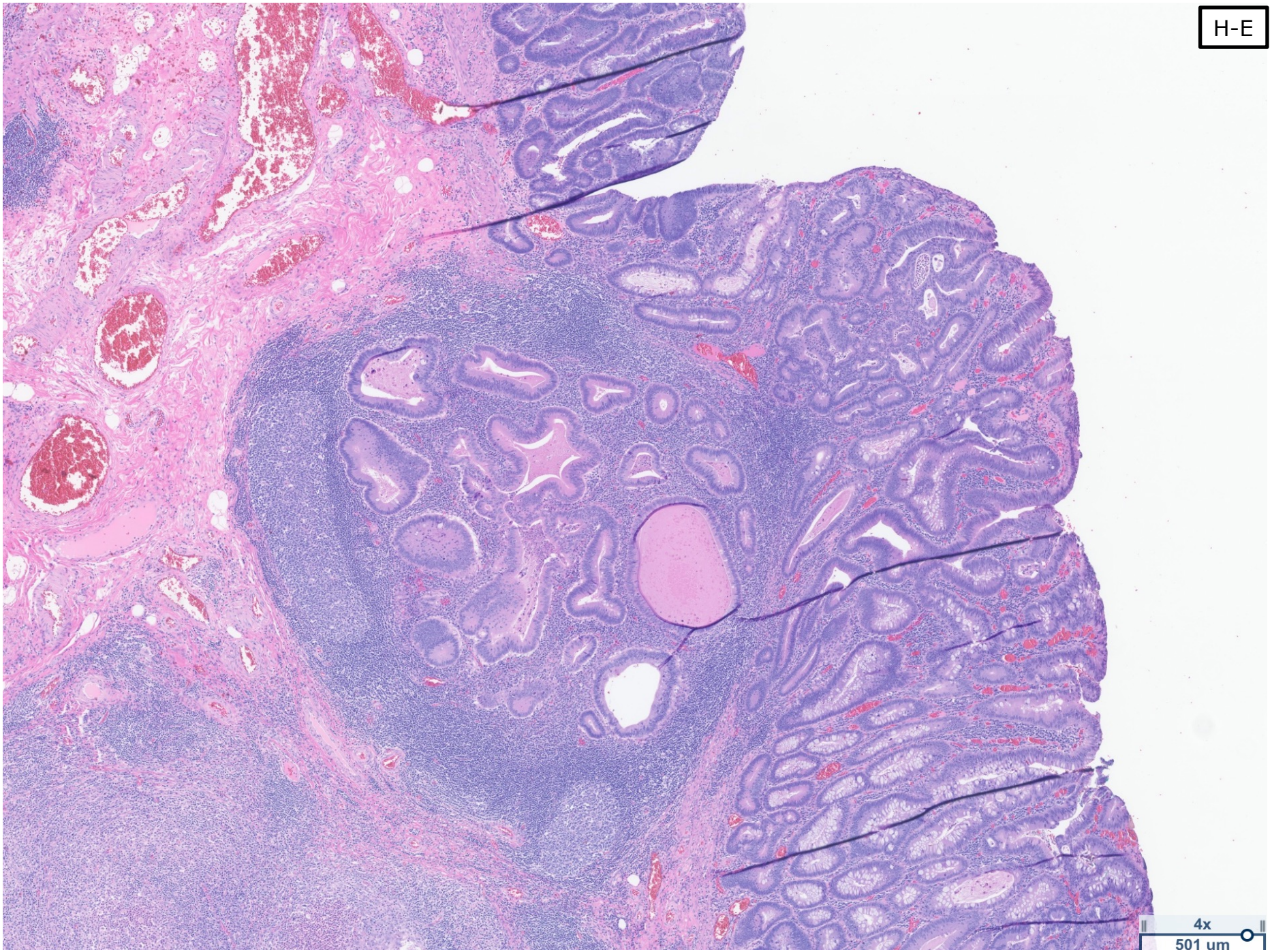
H-E
4x
501 um